J-W WIRELINE COMPANY

GAMMA RAY CCL
CEMENT BOND VDL

Company KERR-McGEE OIL & GAS ONSHORE LP.
Well NELSON 3-35
Field WATTENBERG
County WELD
State CO

Company KERR-McGEE OIL & GAS ONSHORE LP.
Well NELSON 3-35
Field WATTENBERG
County WELD State CO

Location: API # : 05-123-30644-00
SHL: 1535' FNL & 1547' FWL SE NW
EST. BHL: 769' FNL & 2010' FWL NE NW
SEC 35 TWP 2N RGE 68W

Other Services

Permanent Datum GL Elevation 4959
Log Measured From KB
Drilling Measured From KB

Elevation
K.B. 4976
D.F. 4975
G.L. 4959

Date	MARCH-30-2010		
Run Number	ONE		
Depth Driller	8298		
Depth Logger	8198		
Bottom Logged Interval	8195		
Top Log Interval	1500		
Open Hole Size	---------------------		
Type Fluid	WATER		
Density / Viscosity	-----------------------		
Max. Recorded Temp.	222 F		
Estimated Cement Top	1710		
Time Well Ready	-----------------------		
Time Logger on Bottom	---------------------		
Equipment Number	581		
Location	STERLING CO		
Recorded By	MIKE MEISNER		
Witnessed By	LEWIS CAMP		

Borehole Record				Tubing Record			
Run Number	Bit	From	To	Size	Weight	From	To

Casing Record	Size	Wgt/Ft	Top	Bottom
Surface String				
Prot. String				
Production String	4 1/2			
Liner				

<<< Fold Here >>>

All interpretations are opinions based on inferences from electrical or other measurements and we cannot and do not guarantee the accuracy or correctness of any interpretation, and we shall not, except in the case of gross or willful negligence on our part, be liable or responsible for any loss, costs, damages, or expenses incurred or sustained by anyone resulting from any interpretation made by any of our officers, agents or employees. These interpretations are also subject to our general terms and conditions set out in our current Price Schedule.

Comments

CORRECTED DOWN 2' TO PSI OPENHOLE DATED MARCH-12-2010

Database File: nelson 3-25.db
Dataset Pathname: pass4
Presentation Format: scbl_dr
Dataset Creation: Tue Mar 30 15:02:38 2010 by Log Std Casedhole 07122
Charted by: Depth in Feet scaled 1:240

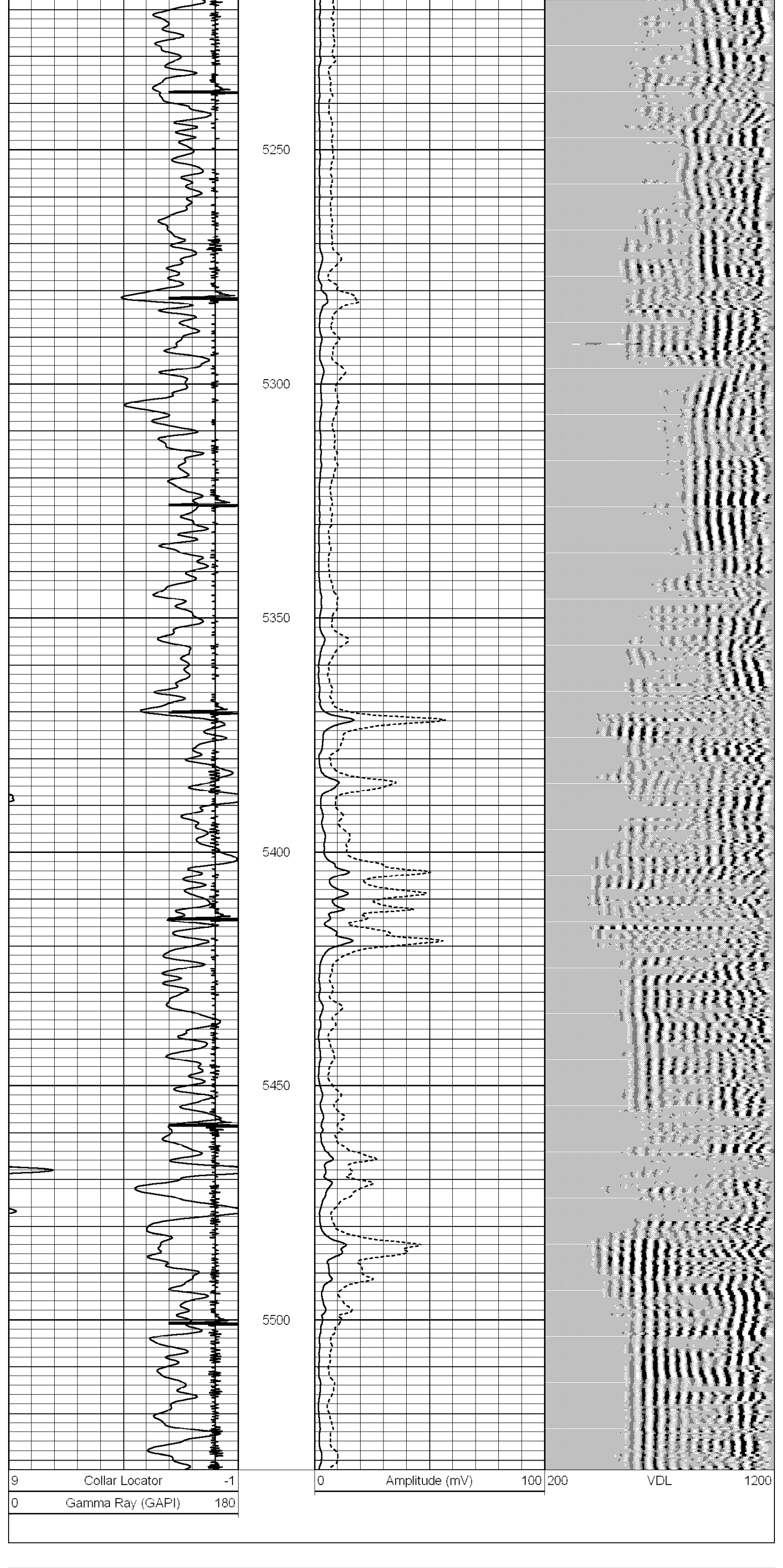

Database File: nelson 3-25.db
Dataset Pathname: pass3
Presentation Format: scbl_dr
Dataset Creation: Tue Mar 30 14:36:48 2010 by Log Std Casedhole 07122
Charted by: Depth in Feet scaled 1:240

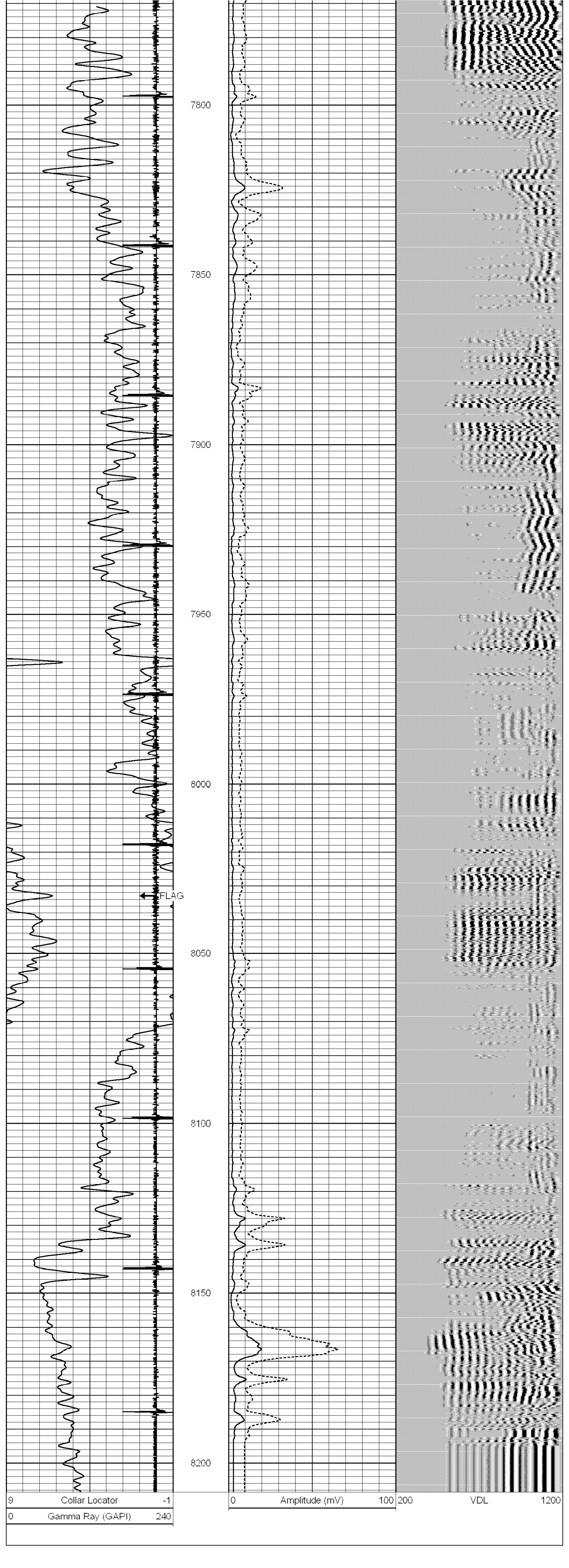Database File: nelson 3-25.db
Dataset Pathname: pass2
Presentation Format: scbl_dr
Dataset Creation: Tue Mar 30 14:28:55 2010 by Log Std Casedhole 07122
Charted by: Depth in Feet scaled 1:240